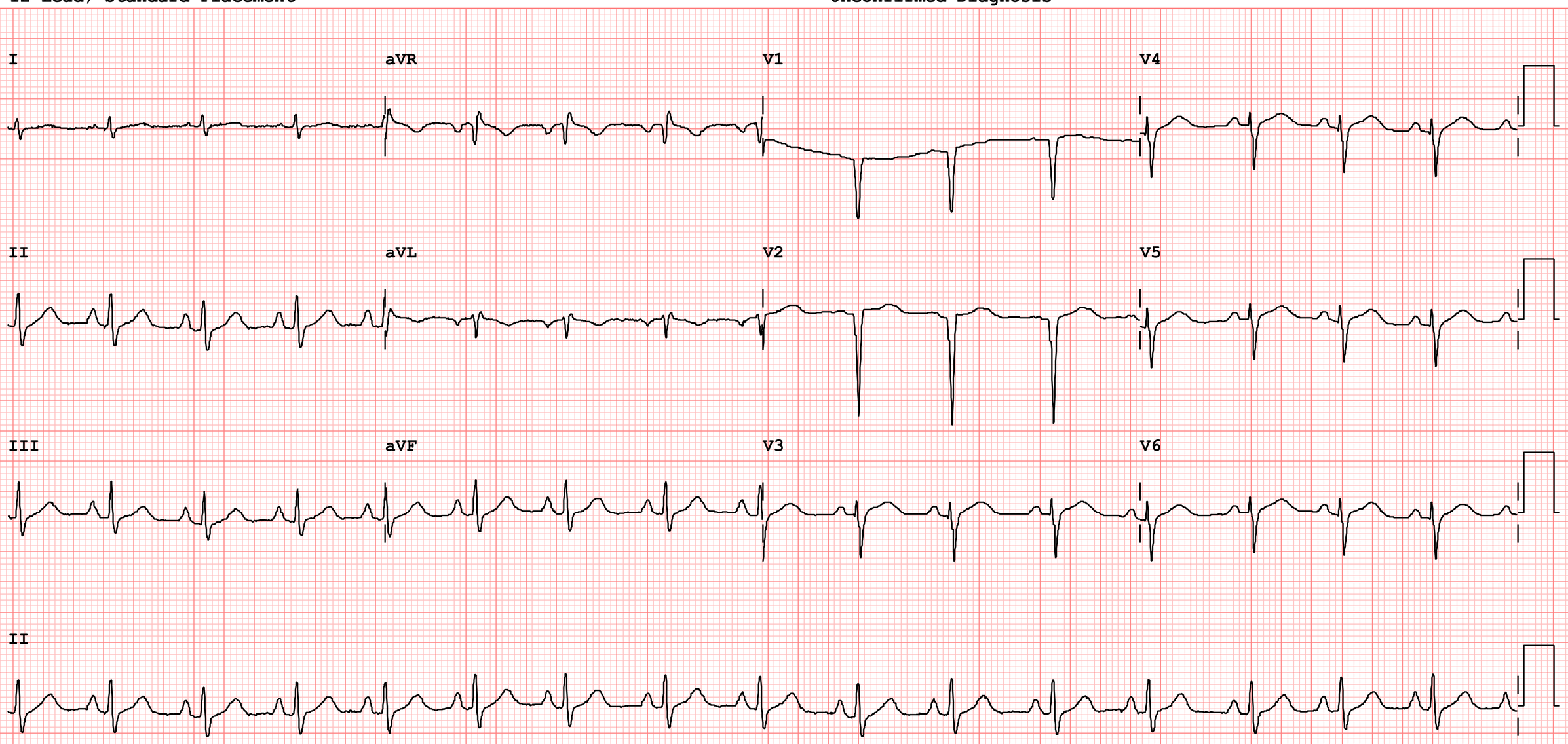
**ALUGUNURI RAJESH** 03/08/2024 11:42:56

35 Years Male SRINIVASA HEART CENTRE,HNK,WGL.

| | | |
|---|---|---|
| Rate | 96 | . SINUS RHYTHM.....normal P axis, V-rate 50- 99 |
| RR | 625 | . RIGHT ATRIAL ENLARGEMENT.....P>0.25mV 2 lds or<-0.24mV aVR/aVL |
| PR | 137 | . ANTEROSEPTAL INFARCT, OLD.....Q >40mS, V1-V2 |
| QRSD | 88 | . BORDERLINE ST ELEVATION, LATERAL LEADS.....ST >0.06mV, I aVL V5 V6 |
| QT | 340 | . BASELINE WANDER IN LEAD(S) V1 |
| QTcB | 430 | |
| QTcF | 398 | |
| --AXIS-- | | |
| P | 83 | |
| QRS | 85 | |
| T | 80 | |

- ABNORMAL ECG -

12 Lead; Standard Placement Unconfirmed Diagnosis




Device: Speed: 25 mm/sec Limb: 10 mm/mV Chest: 10.0 mm/mV F 60~ 0.15-150 Hz 100B CL P?